

CORRECTION

Open Access



Correction to: Adult onset Still's disease in the elderly: a case-based literature review

Arash Mollaeian^{1*}, Jingjing Chen¹, Nina N. Chan¹, Gregory A. Nizialek^{1,2} and Christopher J. Haas^{1,2}

Correction to: *BMC Rheumatol* 5, 12 (2021)

<https://doi.org/10.1186/s41927-021-00183-6>

Following publication of the original article [1], it was reported that the images used for Fig. 3 and Fig. 4 were switched. The correct figures are given in this Correction article and the original article has been corrected.

Author details

¹MedStar Health Internal Medicine Residency Program, Baltimore, MD, USA.

²Georgetown University School of Medicine, Washington, DC, USA.

Published online: 18 May 2021

Reference

1. Mollaeian A, Chen J, Chan NN, Nizialek GA, Haas CJ. Adult onset Still's disease in the elderly: a case-based literature review. *BMC Rheumatol.* 2021; 5(1):12. <https://doi.org/10.1186/s41927-021-00183-6>.

The original article can be found online at <https://doi.org/10.1186/s41927-021-00183-6>.

* Correspondence: arash.mollaeian@medstar.net

¹MedStar Health Internal Medicine Residency Program, Baltimore, MD, USA

Full list of author information is available at the end of the article



© The Author(s). 2021 **Open Access** This article is licensed under a Creative Commons Attribution 4.0 International License, which permits use, sharing, adaptation, distribution and reproduction in any medium or format, as long as you give appropriate credit to the original author(s) and the source, provide a link to the Creative Commons licence, and indicate if changes were made. The images or other third party material in this article are included in the article's Creative Commons licence, unless indicated otherwise in a credit line to the material. If material is not included in the article's Creative Commons licence and your intended use is not permitted by statutory regulation or exceeds the permitted use, you will need to obtain permission directly from the copyright holder. To view a copy of this licence, visit <http://creativecommons.org/licenses/by/4.0/>. The Creative Commons Public Domain Dedication waiver (<http://creativecommons.org/publicdomain/zero/1.0/>) applies to the data made available in this article, unless otherwise stated in a credit line to the data.

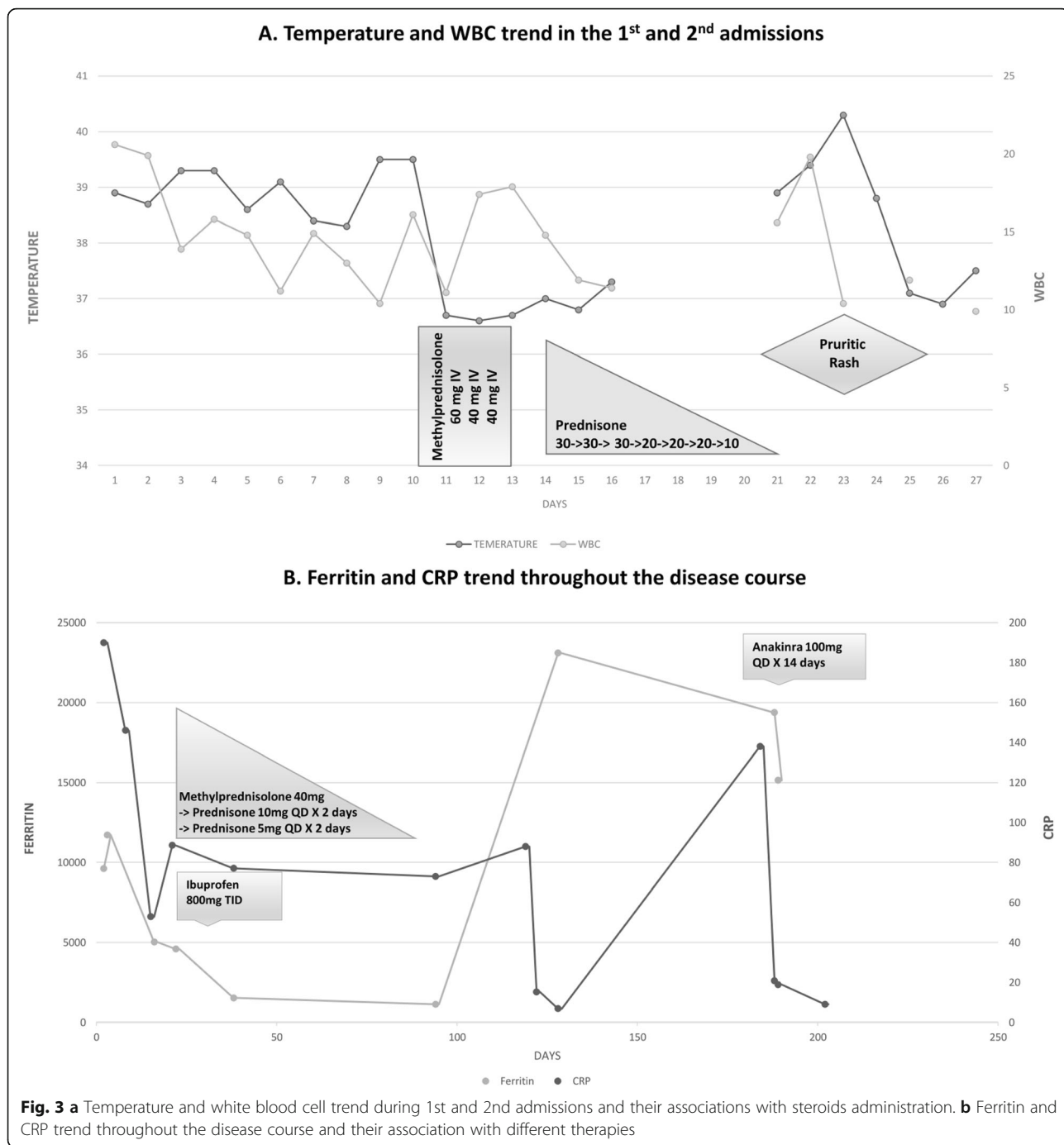

Fig. 3 a Temperature and white blood cell trend during 1st and 2nd admissions and their associations with steroids administration. **b** Ferritin and CRP trend throughout the disease course and their association with different therapies



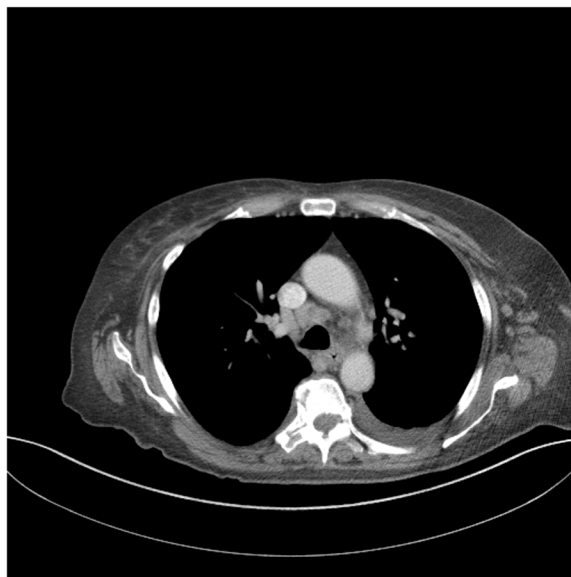

Fig. 4 Computed tomography scan of chest. Multiple mediastinal lymph nodes are present with the largest one measuring 1.75 × 1.0 cm